



PRESENTING CLINICAL SIGNS

History: Diabetes, incontinent.

DATE

12/7/22

ECHOCARDIOGRAPHIC FINDINGS

2D, M-mode, and color Doppler study.

PERFORMED BY:

Tasha

Left atrial size is normal. The mitral valve appears normal. Left ventricular dimensions are normal. Left ventricular systolic function is normal. The aorta and aortic valve appear normal. Right atrial and right ventricular dimensions are normal. The tricuspid valve appears normal. The pulmonary artery and pulmonic valve appear normal. No shunting lesions are visualized. No heartworms are visualized. No pericardial effusion or cardiac masses are seen.

INTERPRETED BY

Keith Blass, DVM,
MS, DACVIM
(Cardiology)

LA - 28.3 mm
LVIDd - 25.5 mm
LVIDs - 15.2 mm
FS - 40.3%
RA - 18.4 mm
LVOT - 1.30 m/s
RVOT - 0.64 m/s

PATIENT

Molly Fuller

ASSESSMENT/RECOMMENDATIONS

Normal echocardiogram

SPECIES

Canine

This examination demonstrates no evidence of structural heart disease.

No therapy is recommended based on this exam.

BREED

Maltese Mix

A recheck echocardiogram is recommended if new physical exam and/or clinical abnormalities suggestive of cardiac dysfunction develop.

SEX

FS

AGE

10 y

WEIGHT

20 lb

HOSPITAL NAME

Dillsburg VC



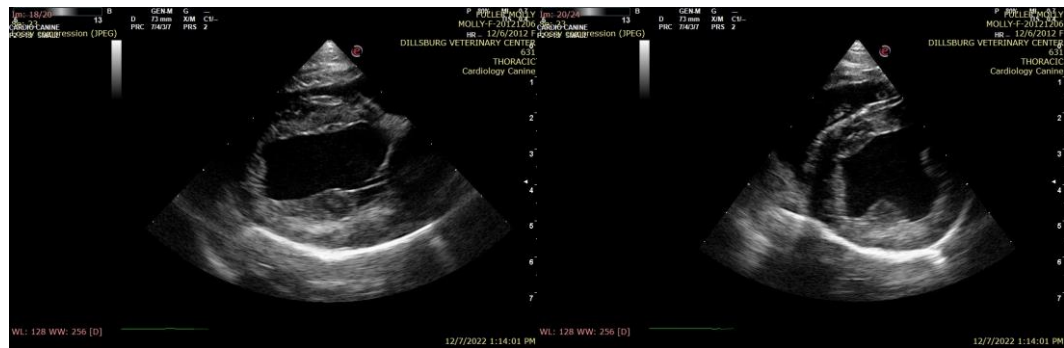

The information and recommendations provided are based on the images presented by the referring veterinarian. No evaluation can be communicated regarding pathology that was not visible in the image/video clips provided.

Thank you for this referral. If the clinical or image interpretation does not parallel your findings or if I can be of any further assistance please contact me.

REFERRING VET

Dr. Pryor

Keith Blass, DVM, MS, DACVIM (Cardiology)



KeithBlass@gmail.com
631-804-5754

DATE

12/7/22

PERFORMED BY:

Tasha

INTERPRETED BY

Keith Blass, DVM,
MS, DACVIM
(Cardiology)

PATIENT

Molly Fuller

SPECIES

Canine

BREED

Maltese Mix

SEX

FS

AGE

10 y

WEIGHT

20 lb

HOSPITAL NAME

Dillsburg VC

REFERRING VET

Dr. Pryor